



KEYCARD

- | | |
|---------------------------------|-----------------------------|
| 1. Glans penis | 15. Spermatic artery & vein |
| 2. Testis | 16. Coccyx |
| 3. Navicular fossa | 17. Anus |
| 4. Prepuce | 18. Vertebra |
| 5. Urethra | 19. Inter vertebral |
| 6. Spermatic cord (cut) | fibro-cartilage |
| 7. Urinary bladder | 20. Common iliac artery |
| 8. Prostate gland | 21. Common iliac vein |
| 9. Symph pubis | 22. External iliac artery |
| 10. Rectal muscles | 23. External iliac vein |
| 11. Fundiform ligament of penis | 24. Internal iliac artery |
| 12. Rectus abdominas | 25. Internal iliac vein |
| 13. Peritoneal cavity | 26. Sphincter muscles |
| 14. Ureter | |



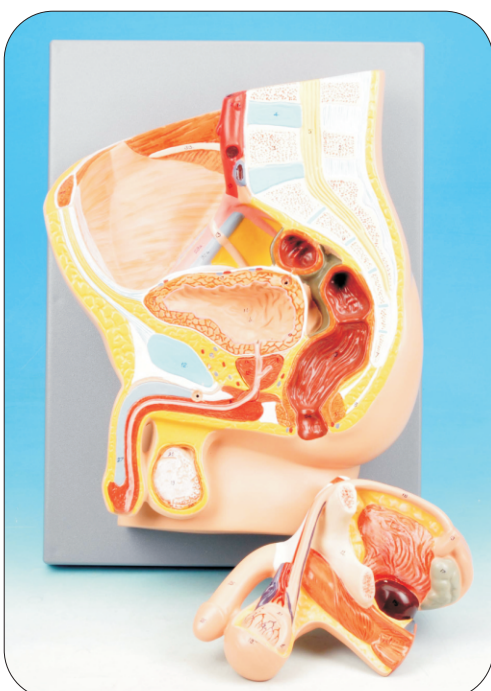

KEYCARD

- | | |
|---------------------------------|-----------------------------|
| 1. Glans penis | 15. Spermatic artery & vein |
| 2. Testis | 16. Coccyx |
| 3. Navicular fossa | 17. Anus |
| 4. Prepuce | 18. Vertebra |
| 5. Urethra | 19. Inter vertebral |
| 6. Spermatic cord (cut) | fibro-cartilage |
| 7. Urinary bladder | 20. Common iliac artery |
| 8. Prostate gland | 21. Common iliac vein |
| 9. Symph pubis | 22. External iliac artery |
| 10. Rectal muscles | 23. External iliac vein |
| 11. Fundiform ligament of penis | 24. Internal iliac artery |
| 12. Rectus abdominas | 25. Internal iliac vein |
| 13. Peritoneal cavity | 26. Sphincter muscles |
| 14. Ureter | |