HUMAN DIGESTIVE CANAL

AM0095



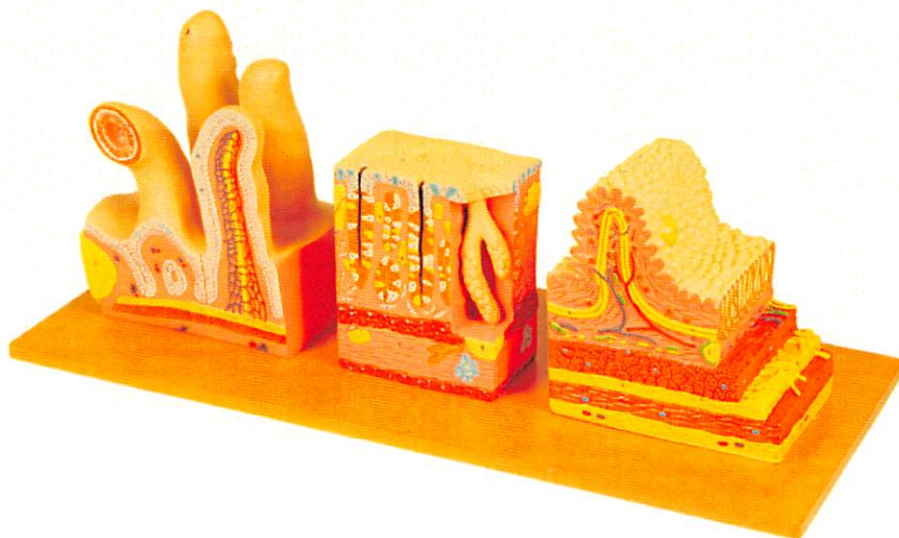

A. INTESTINAL VILLUS

1. Villus
2. Intestinal epithelium
3. Capillary network
4. Vein
5. Artery
6. Intestinal gland
7. Lymphatic lacteal
8. Connective tissue core
9. Lumen of small intestine
10. Intestinal mucosa
11. Villi
12. Lymphoid nodule
13. Columnar epithelial cells

C. INTESTINAL JEJUNUM VILLUS

1. Microvilli
2. Lymphatic nodule
3. Lymphocytes
4. Basal lamina
5. Smooth muscle cells
6. Nerves
7. Artery
8. Vein
9. Lymphatic lacteal
10. Fenestrated capillaries
11. Lymphatic vessel
12. Lamina propria

B. STOMACH WALL

1. Absorptive cell
2. Sensory cell
3. Entero - endocrine cell and adjacent capillary
4. Goblet cell
5. Submucosa
6. Part of muscularis externa
7. Gastric pit
8. Lymphoid nodule