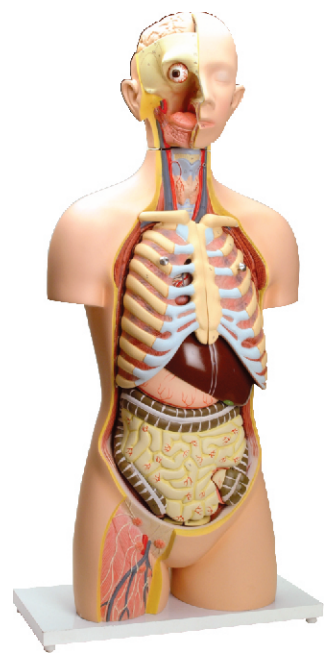


English

- A Brain
- B Skull
- C Eye
- D Ear
- E Lips
- F Teeth
- G Larynx
- H Left Lung
- I Right Lung
- J Ribs
- K Heart
- L Liver
- M Stomach
- N Intestinal Tract

SKULL

- 1 Frontal bone
- 2 Orbital plate
- 3 Ethmoid bone
- 4 Lesser wing of sphenoid
- 5 Greater wing of sphenoid
- 6 Petrous temporal bone
- 7 Parietal bone
- 8 Occipital bone
- 9 Groove for sigmoid sinus
- 10 Dorsum sellae
- 11 Optic nerve
- 12 Internal carotid artery
- 13 Spinal medulla
- 14 Frontal bone
- 15 Coronal suture
- 16 Parietal bone
- 17 Zygomatic process
- 18 Greater wing of sphenoid bone
- 19 Temporal bone
- 20 Nasion
- 21 Nasal bone
- 22 Pterion
- 23 Glabella

NASAL CHAMBER

- 24 Atrium
- 25 Inferior concha
- 26 Inferior meatus
- 27 Middle concha
- 28 Anterior superior alveolar N in maxilla
- 29 Auditory tube
- 30 Spheno-ethmoidal recess

- 31 Superior meatus
- 32 Vestibule of nasal cavity
- 33 Mandible
- 34 Lips
- 35 Soft palate
- 36 Parotid gland
- 37 Sublingual gland
- 38 Submandibular gland
- 39 Mylohyoid muscle
- 40 Dorsum of tongue

LARYNX

- 41 Thyrochoid membrane
- 42 Superior thyroid notch
- 43 Laryngeal prominence
- 44 Cricoid cartilage
- 45 Ring of trachea
- 46 Thyroid gland

CIRCULATORY SYSTEM

- 47 Superior venacava
- 48 R. brachiocephalic vein
- 49 L. brachiocephalic vein
- 50 Ascending aorta
- 51 Brachiocephalic trunk
- 52 R. subclavian vein
- 53 L. subclavian vein
- 54 Subclavian artery
- 55 R. internal jugular vein
- 56 L. internal jugular vein
- 57 R. common carotid artery
- 58 L. common carotid artery
- 59 Descending aorta
- 60 Left principal bronchus
- 61 R. lobar bronchus
- 62 L. lobar bronchus
- 63 L. stem bronchus
- 64 Oesophagus
- 65 L. pulmonary artery
- 66 L. pulmonary vein
- 67 Bronchi
- 68 Bronchial artery
- 69 Bronchial vein
- 70 Bronchioles
- 71 Veinules
- 72 Arterioles
- 73 Facet for costal cartilage
- 74 Diaphragm
- 75 Inferior vena cava

ABDOMEN

- 76 Aorta
- 77 Kidney
- 78 Major Calyx
- 79 Minor Calyx
- 80 Pyramid
- 81 Renal Column
- 82 Cortex
- 83 Suprarenal gland
- 84 Renal artery
- 85 Renal vein
- 86 Superior mesenteric artery
- 87 Supra renal vein
- 88 Spleen
- 89 Splenic vein
- 90 Splenic artery
- 91 Ureter
- 92 Common iliac artery
- 93 Common mac vein
- 94 Urinary bladder
- 95 Sigmoid colon
- 96 Psoas major
- 97 Quadratus lumborum
- 98 Iliacus
- 99 Fascia iliaca
- 100 Medial and lateral lumbo costal arches
- 101 Middle arcuate ligament
- 102 Foramen quadratum
- 103 Transversus & its aponeurosis

HUMAN BRAIN

- 1 Frontal lobe
- 2 Temporal lobe
- 3 Cerebellum
- 4 Olfactory bulb
- 5 Olfactory tract
- 6 Longitudinal fissure
- 7 Optic chiasma
- 8 Optic nerve
- 9 Optic tract
- 10 Mammillary body
- 11 Infundibulum
- 12 Medulla oblongata
- 13 Medulla spinalis
- 14 Lingual spinalis
- 15 Cuneus
- 16 Precuneus
- 17 Paracentral lobule

- 18 Medial frontal gyrus
- 19 Gyrus rectus
- 20 Para terminal gyrus
- 21 Sulcus
- 22 Corpus callosum
- 23 Rostrum of corpus callosum
- 24 Lateral ventricle
- 25 Fornix
- 26 Transverse fissure
- 27 Interthalamic adhesion
- 28 Anterior Commissure
- 29 Pineal body
- 30 Tectum of midbrain
- 31 Tegmentum of brain
- 32 Pons
- 33 Central canal
- 34 4th ventricle
- 35 Uvula
- 36 Pyramis cerebelli

THORACIC WALL WITH RIBS AND LUNGS

- 1 Clavicle
- 2 Sternum
- 3 Manubrium
- 4 Xiphoid process
- 5 Pleura
- 6 Diaphragm
- 7 Lungs
- 8 Muscle of diaphragm
- 9 Facet for 2nd costal cartilage
- 10 Shaft

HEART

- 1 Left auricle
- 2 Right auricle
- 3 Left ventricle
- 4 Right ventricle
- 5 Superior vena cava
- 6 Ascending aorta
- 7 Pulmonary trunk
- 8 Left pulmonary artery
- 9 Right pulmonary artery
- 10 Left pulmonary vein
- 11 Right pulmonary vein
- 12 Inferior venacava
- 13 Auriculo ventricular septum
- 14 Pericardium
- 15 Anterior semilunar valve
- 16 Posterior aortic semilunar valve

- 17 Coronary artery
- 18 Coronary vein
- 19 Tricuspid valve
- 20 Bicuspid valve
- 21 Chordae valve
- 22 Columnae carneae
- 23 Fossa ovalis
- 24 Coronary sinus

STOMACH

- 1 Main body
- 2 Fundus
- 3 Lesser curvature
- 4 Greater curvature
- 5 Angular notch
- 6 Pyloric antrum
- 7 Pyloric canal
- 8 Pylorus
- 9 Oesophagus
- 10 Cardiac notch
- 11 Right gastro epiploic artery
- 12 Left gastro epiploic artery
- 13 Short gastric artery
- 14 Left gastric artery
- 15 Right gastric artery

LIVER

- 1 Right lobe
- 2 Left lobe
- 3 Inferior vena cava
- 4 Gall Bladder
- 5 Attachment of falciform ligament
- 6 Caudate tube
- 7 Caudate process
- 8 Non peritoneal surface (bare area)
- 9 Supra renal impression
- 10 Coronary ligament (inferior layer)
- 11 Renal Impression
- 12 Colic impression
- 13 Duodenal impression
- 14 Quadrate lobe
- 15 Tuber omentale
- 16 Gastric impression
- 17 Hepatic Glirtry proper

- 18 Portal vein
- 19 Bile duct
- 20 Papillary process
- 21 Fissure for ligament venosum
- 22 Falciform ligament
- 23 Oesophageal groove
- 24 Coronary ligament
- 25 Right triangular ligament
- 26 Left triangular ligament

GASTRO-INTESTINAL TRACT

- 1 Transverse colon
- 2 Right colic flexure
- 3 Ascending colon
- 4 Caecum
- 5 Left colic flexure
- 6 Descending colon
- 7 Ileum
- 8 Duodenum
- 9 Pancreas
- 10 Superior pancreaticoduodenal artery
- 11 Head of pancreas
- 12 Neck of pancreas
- 13 Inferior pancreaticoduodenal artery
- 14 Right colic artery
- 15 Superior mesenteric artery
- 16 Superior Mesenteric vein
- 17 Sacculi
- 18 Pancreatic duct
- 19 Vermiform appendix