

- 7 Caudate process
- 8 Non peritoneal surface (bare area)
- 9 Supra renal impression
- 10 Coronary ligament (inferior layer)
- 11 Renal Impression
- 12 Colic impression
- 13 Duodenal impression
- 14 Quadrate lobe
- 15 Tuber omentale
- 16 Gastric impression
- 17 Hepatic artery proper
- 18 Portal vein
- 19 Bile duct
- 20 Papillary process
- 21 Fissure for ligament venosum
- 22 Falciform ligament
- 23 Oesophageal groove
- 24 Coronary ligament
- 25 Right triangular ligament
- 26 Left triangular ligament

GASTRO-INTESTINAL TRACT

- 1 Transverse colon
- 2 Right colic flexure
- 3 Ascending colon
- 4 Caecum
- 5 Left colic flexure
- 6 Descending colon
- 7 Ileum
- 8 Duodenum
- 9 Pancreas
- 10 Superior pancreatic duodenal artery
- 11 Head of pancreas
- 12 Neck of pancreas
- 13 Inferior pancreatic duodenal artery
- 14 Right colic artery
- 15 Superior mesenteric artery
- 16 Superior mesenteric vein
- 17 Sacculi

- 18 Pancreatic duct
- 19 Vermiform appendix

FEMALE REPRODUCTIVE ORGANS

1. Recto uterin ligament
2. Labium majus
3. Labium minus
4. Anus
5. Clitoris
6. Urinary bladder
7. Uterus
8. Round ligament
9. Uterine tube
10. Fimbriated end of fallopian tube
11. Ovarian ligament
12. Mesovarium
13. Vesico uterus ligament
14. Anterior attachment of ischiocavernosus muscles
15. Posterior attachment of ischiocavernosus muscles
16. External anal sphincter muscle
17. Internal anal sphincter muscle
18. Rectum
19. Sigmoid colon
20. Posterior wall of vagina
21. Cervix uteri
22. External urethral orifice
23. Inferior surface of urinary bladder
24. Trigone
25. Superior surface of urinary bladder
26. Symph pubis
27. Mons pubis
28. Retropubic space & venous plexus
29. Transverse perineal ligament

MALE REPRODUCTIVE ORGAN

1. Spermetic cord
2. Testis
3. Epididymis
4. Shaft
5. Glans
6. Anterior attachment of ischiocavernosus muscle
7. Posterior attachment of ischiocavernosus muscle
8. Ductus deferens
9. Vasdefrens
10. Urinary bladder
11. Seminal vesicle
12. Prostate
13. Rectum
14. Anus
15. Ureter cut
16. Symph pubis
17. Suspensory ligament of penis
18. Corpus spongiosum
19. Sinuses
20. External urethral meatus
21. Prepuce
22. Deep dorsal vein
23. Prostratic gland
24. Bulbo urethral gland
25. Deep transverse perenial muscle
26. Superficial perineal muscle
27. External anus sphiencter
28. Perineal body (Raphe)

VERTEBRAL COLUMN

- 1 Spinal cord
- 2 Cervicle vertebrae
- 3 Intercostal nerves
- 4 Thoracic vertebrae
- 5 Posterior longitudinal nerves
- 6 Cauda Equina
- 7 Sacrum
- 8 Posterior sacral foramina



HUMAN TORSO WITH OPEN BACK

Cat. No. : AM 0011A

KEY CARD

Manufactured by :

ELECTRONIC INSTRUMENTATION

6, Industrial Estate, Ambala Cantt. INDIA

email : info@eiscolabs.com

Website : www.eiscolabs.com

MODEL TORSO WITH OPEN BACK

English



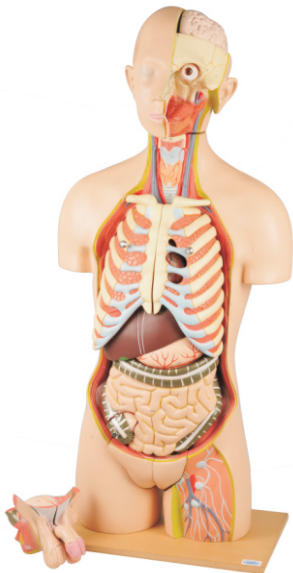

- | | | | |
|---|------------------|----|---------------------------|
| A | Brain | 29 | Auditory tube |
| B | Skull | 30 | Spheno-ethmoidal recess |
| C | Eye | 31 | Superior meatus |
| D | Ear | 32 | Vestibule of nasal cavity |
| E | Lips | 33 | Mandible |
| F | Teeth | 34 | Lips |
| G | Larynx | 35 | Soft palate |
| H | Left Lung | 36 | Parotid gland |
| I | Right Lung | 37 | Sublingual gland |
| J | Ribs | 38 | Sub mandibular gland |
| K | Heart | 39 | Mylohyoid muscle |
| L | Liver | 40 | Dorsum of tongue |
| M | Stomach | | |
| N | Intestinal Tract | | |

SKULL

- 1 Frontal bone
- 2 Orbital plate
- 3 Ethmoid bone
- 4 Lesser wing of sphenoid
- 5 Greater wing of sphenoid
- 6 Petrous temporal bone
- 7 Parietal bone
- 8 Occipital bone
- 9 Groove for sigmoid sinus
- 10 Dorsum sellae
- 11 Optic nerve
- 12 Internal carotid artery
- 13 Spinal medulla
- 14 Frontal bone
- 15 Coronal suture
- 16 Parietal bone
- 17 Zygomatic process
- 18 Greater wing of sphenoid bone
- 19 Temporal bone
- 20 Nasion
- 21 Nasal bone
- 22 Pterion
- 23 Glabella

NASAL CHAMBER

- 24 Atrium
- 25 Inferior concha
- 26 Inferior meatus
- 27 Middle concha
- 28 Anterior superior alveolar N in maxilla

LARYNX

- 41 Thyrohyoid membrane
- 42 Superior thyroid notch
- 43 Laryngeal prominence
- 44 Cricoid cartilage
- 45 Ring of trachea
- 46 Thyroid gland

CIRCULATORY SYSTEM

- 47 Superior venacava
- 48 R. brachiocephalic vein
- 49 L. brachiocephalic vein
- 50 Ascending aorta
- 51 Brachiocephalic trunk
- 52 R. subclavian vein
- 53 L. subclavian vein
- 54 Subclavian artery
- 55 R. internal jugular vein
- 56 L. internal jugular vein
- 57 R. common carotid artery
- 58 L. common carotid artery
- 59 Descending aorta
- 60 Left principal bronchus
- 61 R. lobar bronchus
- 62 L. lobar bronchus
- 63 L. stem bronchus
- 64 Oesophagus
- 65 L. pulmonary artery
- 66 L. pulmonary vein
- 67 Bronchi
- 68 Bronchial artery
- 69 Bronchial vein
- 70 Bronchioles
- 71 Veinules
- 72 Arterioles
- 73 Facet for costal cartilage

- 74 Diaphragm
- 75 Inferior vena cava

ABDOMEN

- 76 Aorta
- 77 Kidney
- 78 Major Calyx
- 79 Minor Calyx
- 80 Pyramid
- 81 Renal Column
- 82 Cortex
- 83 Suprarenal gland
- 84 Renal artery
- 85 Renal vein
- 86 Superior mesenteric artery
- 87 Supra renal vein
- 88 Spleen
- 89 Splenic vein
- 90 Splenic artery
- 91 Ureter
- 92 Common iliac artery
- 93 Common iliac vein
- 94 Urinary bladder
- 95 Sigmoid colon
- 96 Psoas major
- 97 Quadratus lumborum
- 98 Iliacus
- 99 Fascia iliaca
- 100 Medial and lateral lumbo costal arches
- 101 Middle arcuate ligament
- 102 Foramen quadratum
- 103 Transversus & its aponeurosis

CUT SECTION OF HEAD

- 1 Spinal cord
- 2 Left semi spinalis capitis
- 3 Spinous process
- 4 Inferior pharyngeal constrictor
- 5 Oesophagus
- 6 Wind pipe
- 7 Left levator scapulae
- 8 Splenius capitis
- 9 Logus colli
- 10 Sternodeidomastoid
- 11 Right semi spinalis capitis
- 12 Body of vertebrae
- 13 Right levator scapulae
- 14 Transverse process

HUMAN BRAIN

- 1 Frontal lobe
- 2 Temporal lobe
- 3 Cerebellum
- 4 Olfactory bulb
- 5 Olfactory tract
- 6 Longitudinal fissure
- 7 Optic chiasma
- 8 Optic nerve
- 9 Optic tract
- 10 Mammillary body
- 11 Infundibulum
- 12 Medulla oblongata
- 13 Medulla spinalis
- 14 Lingual spgyrus
- 15 Cuneus
- 16 Precuneus
- 17 Paracentral lobule
- 18 Medial frontal gyrus
- 19 Gyrus rectus
- 20 Para terminal gyrus
- 21 Sulcus
- 22 Corpus callosum
- 23 Rostrum of corpus callosum
- 24 Lateral ventricle
- 25 Fornix
- 26 Transverse fissure
- 27 Interthalamic adhesion
- 28 Anterior Commissure
- 29 Pineal body
- 30 Tectum of midbrain
- 31 Tegmentum of brain
- 32 Pons
- 33 Central canal
- 34 4th ventricle
- 35 Uvula
- 36 Pyramid cerebelli

THORACIC WALL WITH RIBS AND LUNG

1. Clavicle
2. Sternum
3. Manubrium
4. Xiphoid process
5. Pleura
6. Diaphragm
7. Lungs
8. Muscle of diaphragm
9. Facet for 2nd costal cartilage
10. Shaft

HEART

- 1 Left auricle
- 2 Right auricle
- 3 Left ventricle
- 4 Right ventricle
- 5 Superior vena cava
- 6 Ascending aorta
- 7 Pulmonary trunk
- 8 Left pulmonary artery
- 9 Right pulmonary artery
- 10 Left pulmonary vein
- 11 Right pulmonary vein
- 12 Inferior venacava
- 13 Auriculo ventricular septum
- 14 Pericardium
- 15 Anterior semilunar valve
- 16 Posterior aortic semilunar valve
- 17 Coronary artery
- 18 Coronary vein
- 19 Tricuspid valve
- 20 Bicuspid valve
- 21 Chordia tendinea
- 22 Columna carnea
- 23 Fossa ovalis
- 24 Coronary sinus

STOMACH

- 1 Main body
- 2 Fundus
- 3 Lesser curvature
- 4 Greater curvature
- 5 Angular notch
- 6 Pyloric antrum
- 7 Pyloric canal
- 8 Pylorus
- 9 Oesophagus
- 10 Cardiac notch
- 11 Right gastro epiploic artery
- 12 Left gastro epiploic artery
- 13 Short gastric artery
- 14 Left gastric artery
- 15 Right gastric artery

LIVER

- 1 Right lobe
- 2 Left lobe
- 3 Inferior vena cava
- 4 Gall Bladder
- 5 Attachment of falciform ligament
- 6 Caudate tube