

HUMAN TORSO WITH HEAD

AM0007UNS



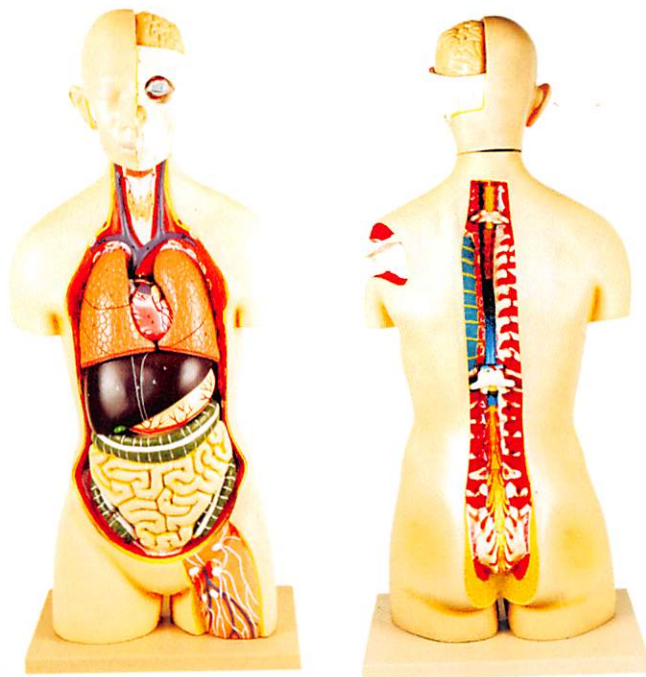

- a Brain
- b Skull
- c Eye
- d Ear
- e Lips
- f Teeth
- g Larynx
- h Left Lung
- i Right Lung
- j Ribs
- k Heart
- l Liver
- m Stomach
- n Intestinal Tract

LARYNX

- 1 Thyrohyoid membrane
- 2 Superior thyroid notch
- 3 Laryngeal prominence
- 4 Cricoid cartilage
- 5 Ring of trachea
- 6 Thyroid gland

CIRCULATORY SYSTEM

- 7 Superior venacava
- 8 R. brachiocephalic vein
- 9 L. brachiocephalic vein
- 10 Ascending aorta
- 11 Brachiocephalic trunk
- 12 R. subclavian vein
- 13 L. subclavian vein
- 14 Subclavian artery
- 15 R. internal jugular vein
- 16 L. internal jugular vein
- 17 R. common carotid artery
- 18 L. common carotid artery
- 19 Descending aorta
- 20 Left principal bronchus
- 21 R. lobar bronchus
- 22 L. lobar bronchus
- 23 L. stem bronchus
- 24 Oesophagus
- 25 L. pulmonary artery
- 26 L. pulmonary vein
- 27 Bronchi
- 28 Bronchial artery
- 29 Bronchial vein
- 30 Bronchioles
- 31 Veinules
- 32 Arterioles
- 33 Facet for costal cartilage
- 34 Diaphragm
- 35 Inferior vena cava

ABDOMEN

- 36 Aorta
- 37 Kidney
- 38 Major Calyx
- 39 Minor Calyx
- 40 Pyramid
- 41 Renal Column
- 42 Cortex
- 43 Suprarenal gland
- 44 Renal artery
- 45 Renal vein
- 46 Superior mesenteric artery
- 47 Supra renal vein
- 48 Spleen

- 49 Splenic vein
- 50 Splenic artery
- 51 Ureter
- 52 Common iliac artery
- 53 Common iliac vein
- 54 Urinary bladder
- 55 Sigmoid colon
- 56 Psoas major
- 57 Quadratus lumborum
- 58 Iliacus
- 59 Fascia iliaca
- 60 Medial and lateral lumbo
- Costal arches
- 61 Middle arcuate ligament

HUMAN BRAIN

- 1 Frontal lobe
- 2 Temporal lobe
- 3 Cerebellum
- 4 Olfactory bulb
- 5 Olfactory tract
- 6 Longitudinal fissure
- 7 Optic chiasma
- 8 Optic nerve
- 9 Optic tract
- 10 Mammillary body
- 11 Infundibulum
- 12 Medulla oblongata
- 13 Medulla spinalis
- 14 Lingual spinalis
- 15 Cuneus
- 16 Precuneus
- 17 Paracentral lobule
- 18 Medial frontal gyrus
- 19 Gyrus rectus
- 20 Para terminal gyrus
- 21 Sulcus
- 22 Corpus callosum
- 23 Rostrum of corpus callosum

- 24 Lateral ventricle
- 25 Fornix
- 26 Transverse fissure
- 27 Interthalamic adhesion
- 28 Anterior Commissure
- 29 Pineal body
- 30 Tectum of mid brain
- 31 Tegmentum of mid brain
- 32 Pons
- 33 Central canal
- 34 4th ventricle
- 35 Uvula
- 36 Pyramis cerebelli

HUMAN LUNGS

Right Lung

- 1 Upper lobe
- 2 Middle lobe
- 3 Lower lobe

Left Lung

- 4 Upper lobe
- 5 Lower lobe

HEART

- 1 Left atrium
- 2 Right atrium
- 3 Left ventricle
- 4 Right ventricle
- 5 Superior vena cava

- 6 Ascending aorta
- 7 Pulmonary trunk
- 8 Left pulmonary artery
- 9 Right pulmonary artery
- 10 Left pulmonary vein
- 11 Right pulmonary vein
- 12 Inferior venacava
- 13 Auriculo ventricular septum
- 14 Pericardium
- 15 Semilunar valve
- 16 Posterior aortic semilunar valve
- 17 Coronary artery
- 18 Coronary vein
- 19 Tricuspid Valve
- 20 Bicuspid Valve
- 21 Chordia tendinea
- 22 Columna carnea
- 23 Fossa aialis
- 24 Coronary Sinus

STOMACH

- 1 Main body
- 2 Fundus
- 3 Lesser curvature
- 4 Greater curvature
- 5 Angular notch
- 6 Pyloric antrum
- 7 Pyloric canal
- 8 Pylorus
- 9 Oesophagus
- 10 Cardiac notch
- 11 Right gastro epiploic artery
- 12 Left gastro epiploic artery
- 13 Short gastric artery
- 14 Left gastric artery
- 15 Right gastric artery

LIVER

- 1 Right lobe
- 2 Left lobe
- 3 Inferior venacava
- 4 Gall Bladder
- 5 Attachment of falciform ligament
- 6 Caudate tube
- 7 Caudate process
- 8 Non peritoneal surface (bare area)
- 9 Supra renal impression
- 10 Coronary ligament (inferior layer)
- 11 Renal impression
- 12 Colic impression
- 13 Duodenal impression
- 14 Quadrate lobe
- 15 Tuber omentale
- 16 Gastric impression
- 17 Hepatic artery proper
- 18 Portal vein
- 19 Bile duct
- 20 Papillary process
- 21 Fissure for ligament venosum
- 22 Falciform ligament
- 23 Oesophageal groove
- 24 Coronary ligament
- 25 Right triangular ligament
- 26 Left triangular ligament

GASTRO-INTESTINAL TRACT

- 1 Transverse colon
- 2 Right colic flexure
- 3 Ascending colon
- 4 Caecum
- 5 Left colic flexure
- 6 Descending colon
- 7 Ileum
- 8 Duodenum
- 9 Pancreas
- 10 Superior pancreatic duodenal artery
- 11 Head of pancreas
- 12 Neck of pancreas
- 13 Inferior pancreatic duodenal artery
- 14 Right colic artery
- 15 Superior mesenteric artery
- 16 Superior Mesenteric vein
- 17 Sacculi
- 18 Pancreatic duct
- 19 Vermiform appendix

SKULL

- 1 Frontal bone
- 2 Parietal bone
- 3 Temporal bone
- 4 Occipital bone
- 5 Sphenoid bone
- 6 Zygomatic bone
- 7 Maxilla
- 8 Mandible
- 9 Pterion
- 10 Nasion
- 11 Nasal bone
- 12 Lacrimal bone

INTERNAL SKULL

- 1 Frontal bone
- 2 Orbital part
- 3 Ethmoid bone
- 4 Lesser wing
- 5 Greater wing
- 6 Basis-occipital
- 7 Lateral condylar part
- 8 Squamous part

VERTEBRAL COLUMN

- 1 Cervicle vertebrae
- 2 Thoracic vertebrae
- 3 Lumbar vertebrae
- 4 Pedicle (cut surface)
- 5 Posterior longitudinal ligament
- 6 Inter vertebral disc
- 7 Cauda Equina

SHOULDER JOINT

- 1 Scapula
- 2 Head of Humerous
- 3 Humerus